

### **Case Report**

## **Pulmonary Research and Respiratory Care**

ISSN: 2575-9779

# Polycythernia Vera induced Chronic Thromboembolic Pulmonary Hypertension

#### Geng-Peng Lin MD\*, Yi-Feng Luo MD, Yu-Biao GuoMD and Can-Mao Xie MD

Respiratory Department, The First Affiliated Hospital of Sun Yat-sen University, Institute of Respiratory Diseases of Sun Yat-Sen University, China

\*Corresponding Author: Geng-Peng Lin, Respiratory Department, The First Affiliated Hospital of Sun Yat-sen University, Institute of Respiratory Diseases of Sun Yat-Sen University, China.

Received: May 18, 2017; Published: May 22, 2017

Volume 1 Issue 1 May 2017
© All Copy Rights are Reserved by Geng-Peng Lin., *et al.* 

#### **Case Report**

A 47-year-old man presented with progressive dyspnea over a period of 4 years. On physical examination, central cyanosis and nail clubbing were present. Cardiac examination revealed left parasternal heave and P2 > A2 on auscultation. The hemoglobin level was 22.0g per liter. Arterial blood gas analysis showed a pH of 7.42, a  $PaO_2$  of 44 mmHg, and a PaCO2 of 38 mmHg when he was breathing ambient air. A transthoracic echocardiogram exhibited right ventricular enlargement, severe tricuspid regurgitation and an estimated pulmonary-artery pressure of 112 mmHg. Plain (Figure1A) and contrast-enhanced (Figure1B) CT scan of the chest showed eccentric thrombotic material within the pulmonary arteries, with scattered calcification in the thrombi (arrow). The pulmonary-to-aorta diameter ratio was over 3. Enlargement of pulmonary arteries were also present (Figure1C, arrow). Bone marrow study showed erythroid hyperplasia and a mutation of JAK2V617F (mutation: wild-type 30.2). The diagnose of polycythernia vera was established. Hydroxyurea and warfarin were prescribed. Six months after discharge, his physical status worsened gradually but he refused to receive surgery.

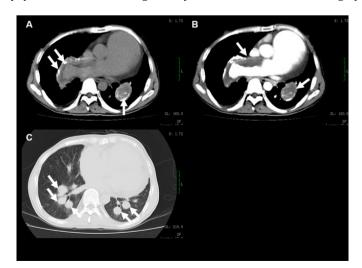

#### Discussion

Chronic thromboembolic pulmonary hypertension (CTPH) is one of the most common causes of pulmonary hypertension (PH), according to the recent clinical classification of PH [1]. Myeloproliferative diseases, especially polycythaemia vera and essential thrombocytosis, have been reported to be related to the development of CTPH. Pulmonary endarterectomy could be the treatment of choice in selected patients, however, the prognosis remains poor [2].

#### Acknowledgement

The authors acknowledge financial support from the National Natural Science Foundation of China (81502492) and the PhD Start-up Fund of Natural Science Foundation of Guangdong Province (2014A030310167).

#### References

- 1. Simonneau G., et al. "Updated clinical classification of pulmonary hypertension". *Journal of the American College of Cardiology* 54.1 (2009): S43–S54.
- 2. Adir Y., *et al.* "Pulmonary hypertension in patients with chronic myeloproliferative disorders". *European Respiratory Review* 35.6 (2010): 1396-1406.